**Supplemental Table 1. Summary of likely composition of WTC dust and smoke**

<b><u>Category</u></b>	<b><u>Elements</u></b>
Construction debris	pulverized cement, glass fragments, paint particles, gypsum, calcite, and silica
Inorganic compounds and metals	chromium, magnesium, aluminium, barium, Silicon, mercury, lead, and titanium
Fibers	glass, chrysotile asbestos, and gypsum
Organic compounds	polyaromatic hydrocarbons (PAHs), polychlorinated biphenyls (PCB's), freon, benzene, and pesticides
Diesel exhaust fumes from vehicles and Machinery involved in rescue and relief Operations and gases	PAHs, carbon monoxide and hydrogen sulfide

**Supplemental Table 2. Summary of clinical, WTC exposure, PFT and HCRT findings**

Code	Age/Sex	Occupation	WTC Exposure	PFT			HCRT
				<u>FVC</u> (%)	<u>FEV1</u> (%)	<u>DLCO</u> (%)	
A	59/F	Health care worker	9/11: 4 hrs (directly in the dust cloud) *Lived/worked in the area <b>Total: 41 days or 352 hrs</b>	41	45	40	Bilateral <u>bronchiectasis</u> , scattered peripheral fibrosis and scattered ground glass changes. On end expiratory CT, <u>there</u> are several small interspersed lucent phase <u>areas</u> in both lower lobes and the right middle lobe suggestive of areas of air trapping
B	59/M	Engineer	9/11: 12 hrs ( <u>some</u> dust but not in the <u>cloud</u> of dust) <b>Total: 90 days or 1080 hours</b>	81	84	96	Diffuse interstitial nodular pattern (D/N): Prominent interstitial marking with intermixed <u>bronchiectatic</u> changes Multiple pulmonary non-specific <u>nodules</u>
C	49/M	Building Cleaner	9/12 – 9/19: ( <u>no</u> data about cloud) <b>Total: 8 days or 102 hrs</b>	51	56	35	Sub pleural interstitial linear and ground glass changes; mild increased lymph nodes
D	40/M	Health care worker	9/11: 16 hrs ( <u>caught</u> directly in the cloud) <b>Total: 95 days or 1520 hrs</b>	65	70	ND	Moderate to severe air-trapping (AT)
E	46/F	Law enforcement	9/11: 12 hrs ( <u>caught</u> in the cloud) <b>Total: 41 days or 352 hrs</b>	65	69	46	Peripheral changes UIP type; questionable <u>mediastinal</u> nodes
F	55/F	Building Cleaner	9/12: 12 hrs (1 <sup>st</sup> day of arrival) <b>Total: 73 days or 660 hrs</b>	114	114	93	Moderate severe air-trapping (AT)
G	55/M	Law enforcement	9/11: 18 hrs ( <u>sig.</u> Dust but not caught in <u>the</u> cloud) <b>Total: 101 days or 1236 hours</b>	100	96	ND	Borderline Calcified nodes, central <u>peribronchial</u> interstitial disease amorphous mass like in density in <u>RML</u> .

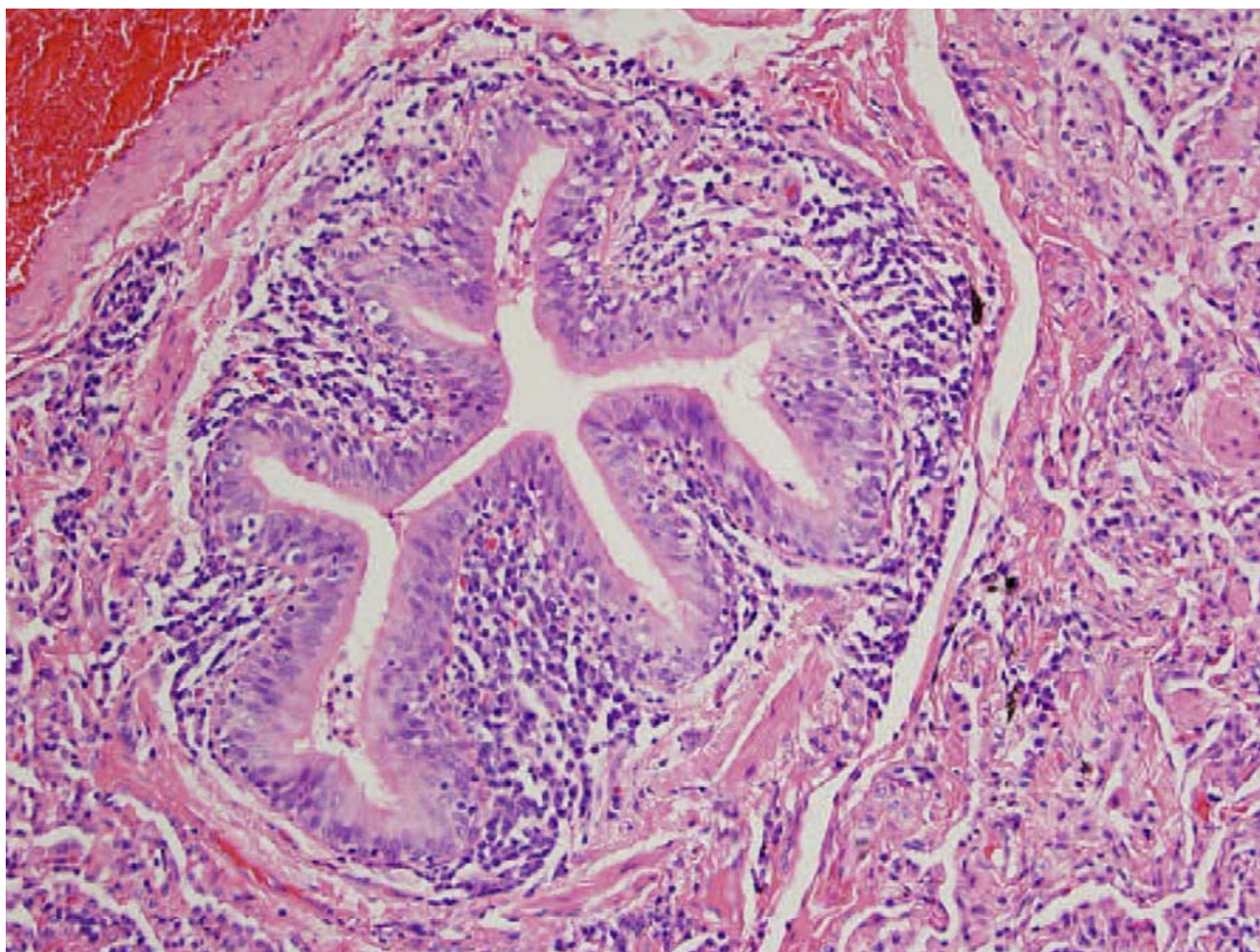

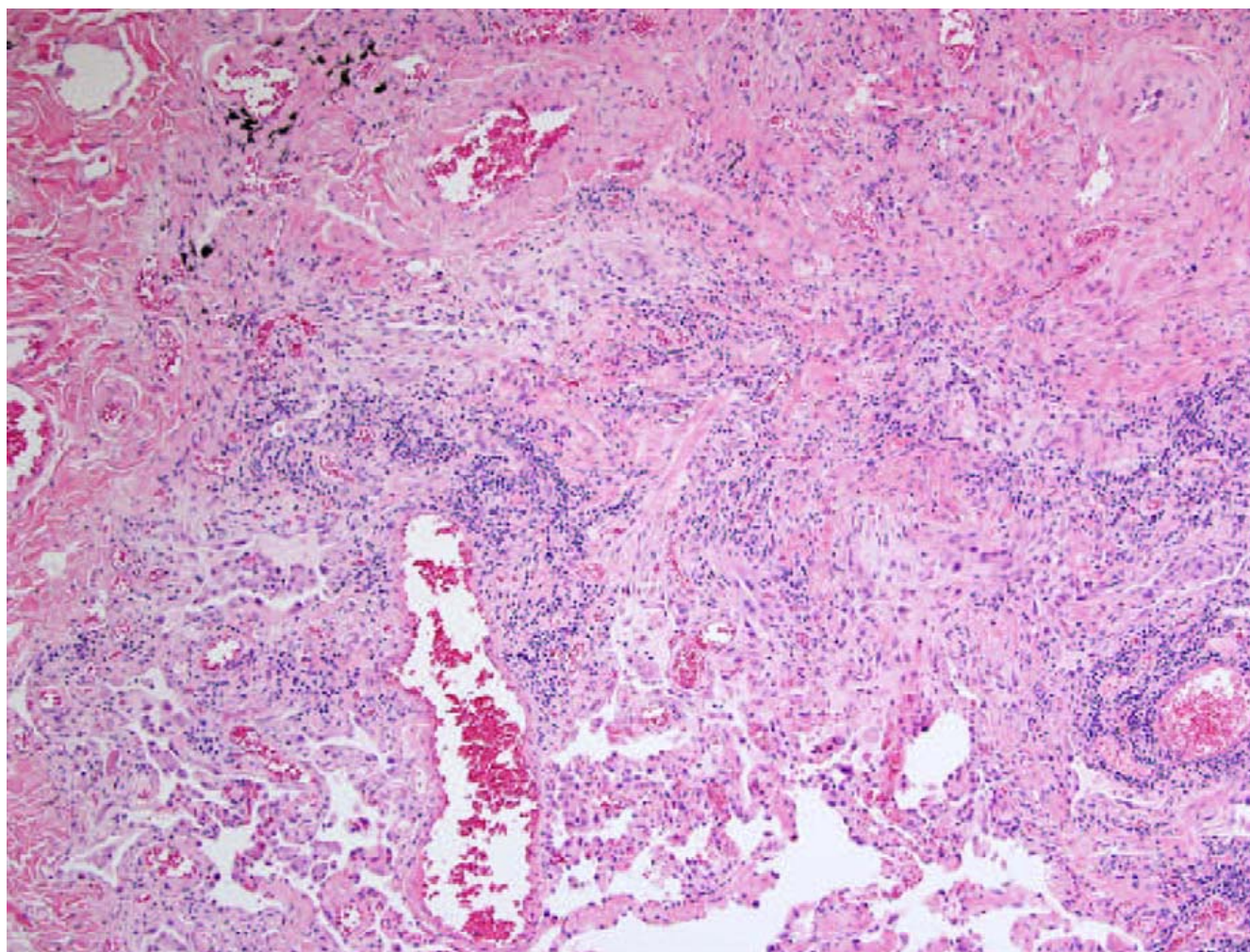

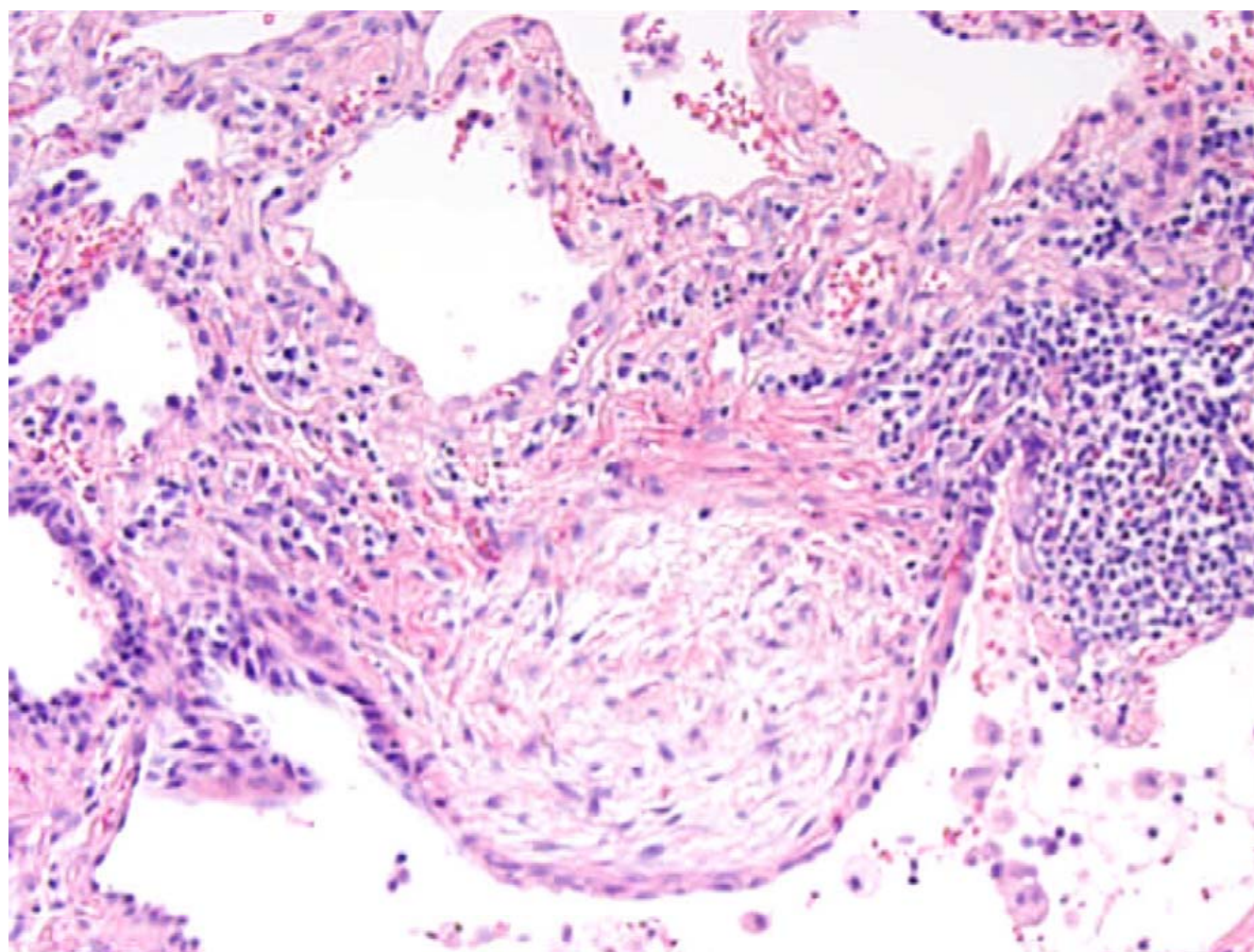

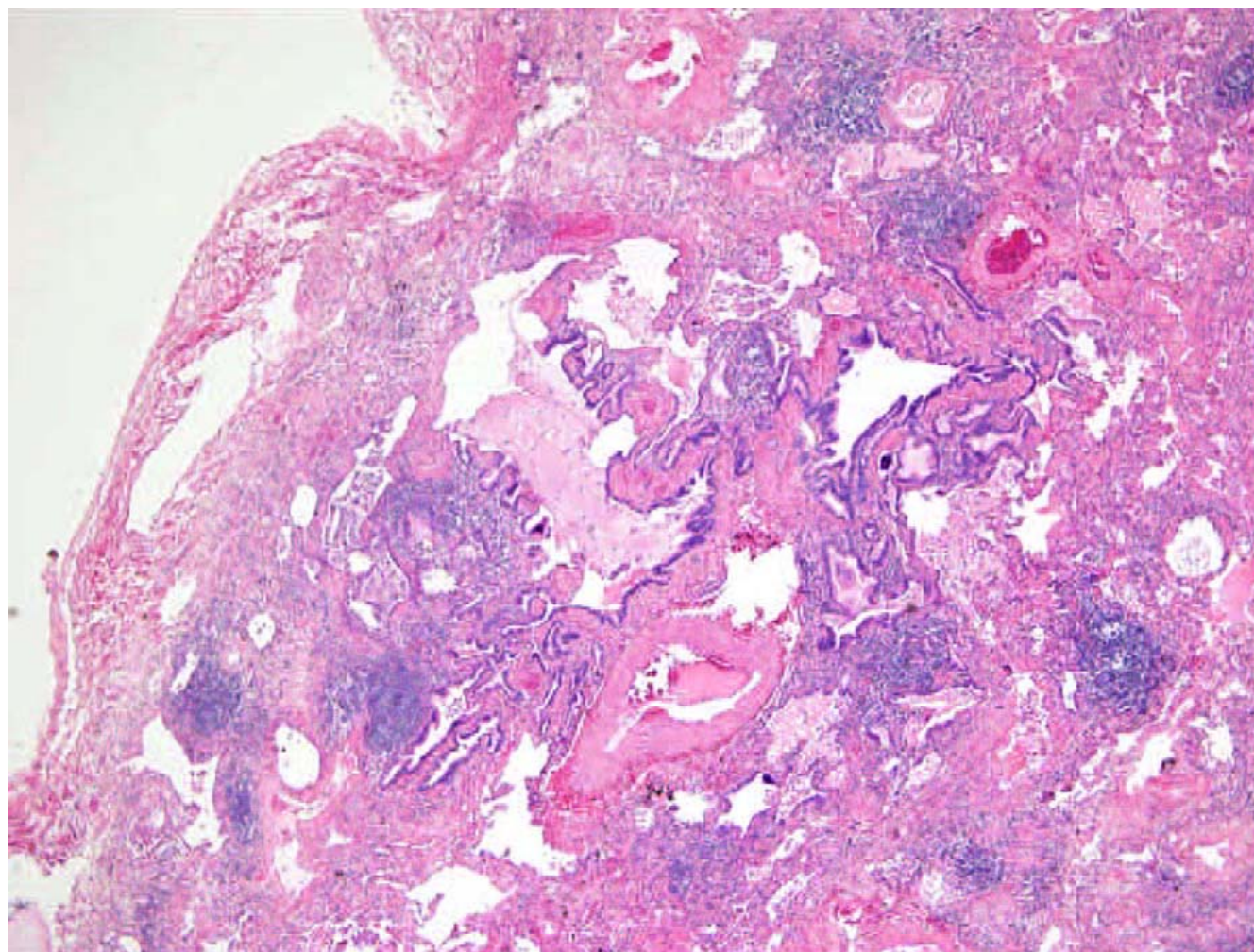

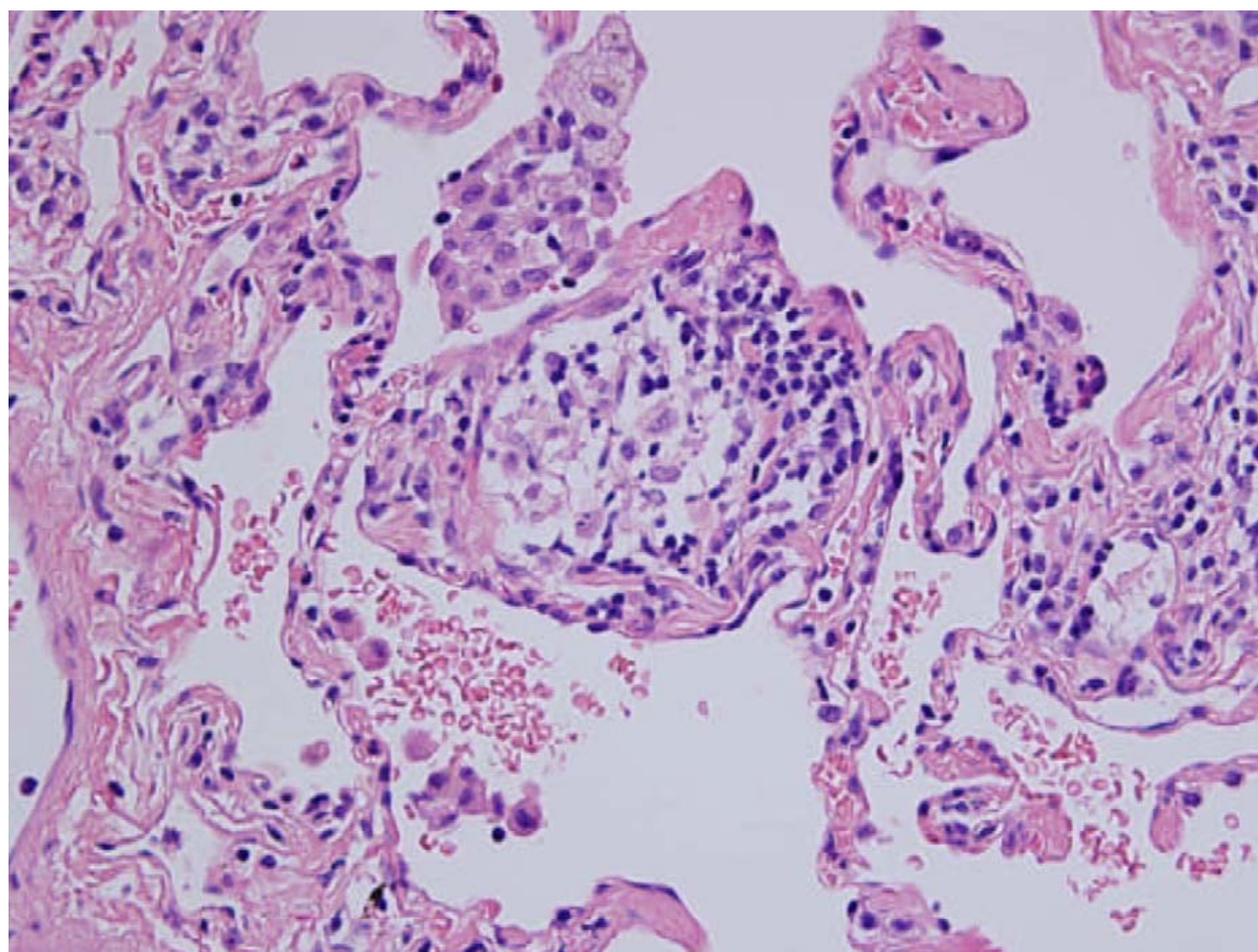

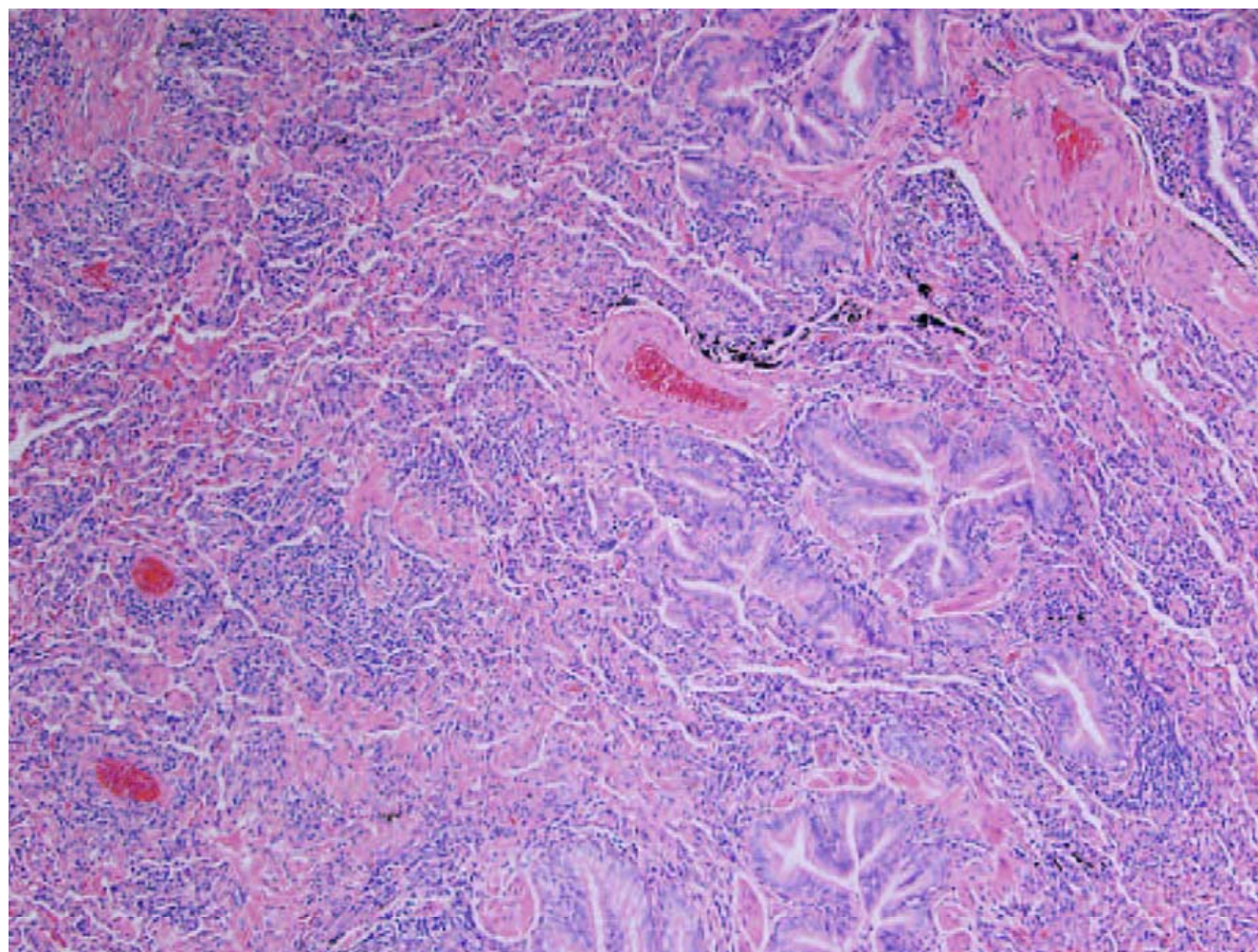

Supplemental Micrographs to Ms  
LUNG DISEASE in RESPONDERS EXPOSED to WTC DUST/SMOKE  
By  
M Wu, RE Gordon, R Herbert, M Padilla, J Moline, D Mendelson, V Little,  
W Travis and J Gil

---

Captions of supplemental histological micrographs:

Fig 1A- Patient D: Bronchiole with mild chronic inflammation

Fig 1B- Patient A: Lung parenchyma showing severe lung fibrosis with spatial variability

Fig 1C- Patient E: Large fibroblastic focus, subepithelial.

Fig 1D- Patient C: Central bronchiole surrounded by fibrotic area with bronchiolar metaplasia (peribronchiolar fibrosis)

Fig 1E- Patient G: Lung with substantial accumulation of interstitial lymphocytes. Note macrophages in alveolar space.

Fig 1F- Patient B: Lung fibrosis with severe lymphocytic infiltrates in the interstitial compartment and fibrosis.